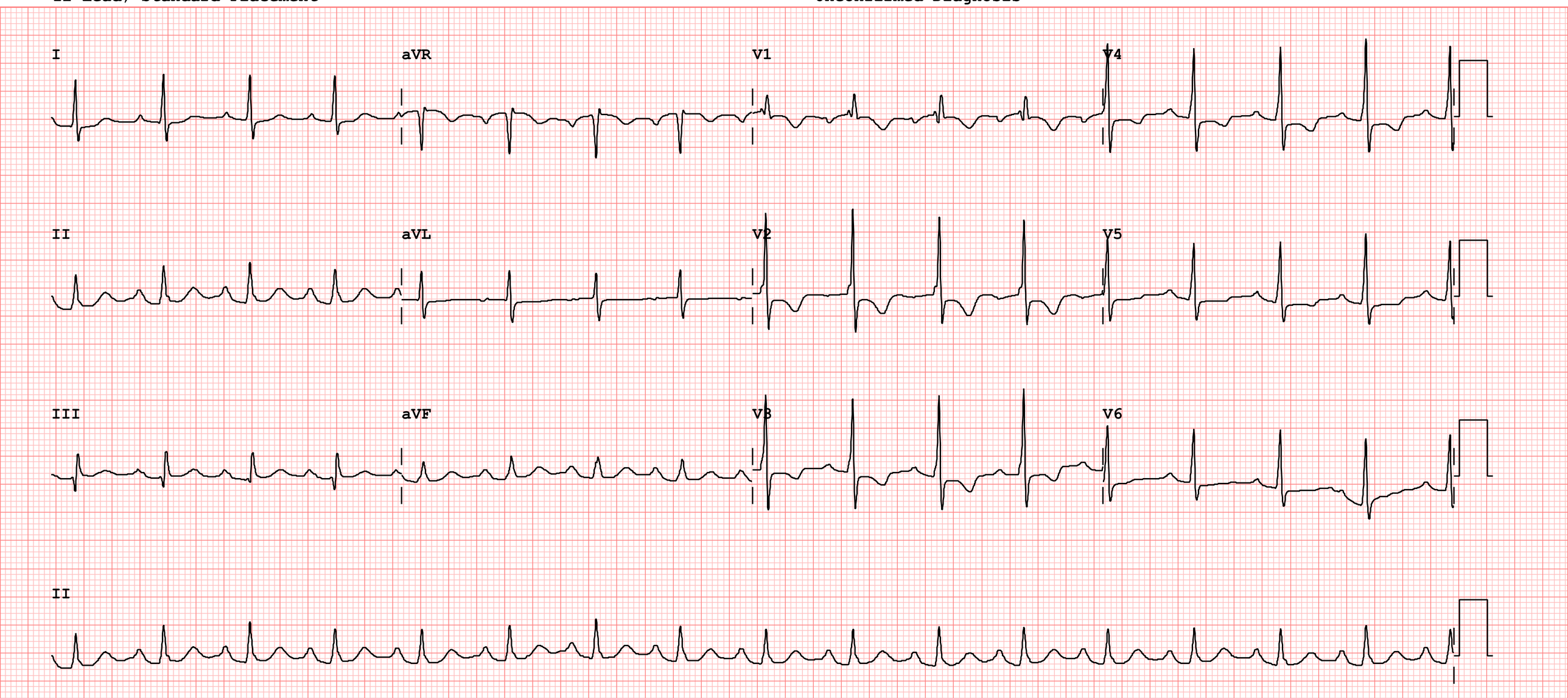
TASLEEMBANU 02/07/2022 18:09:36

76 Years Female SRINIVASA HEART CENTRE,HNK,WGL.

Rate	98	. SINUS RHYTHM.....normal P axis, V-rate 50- 99
RR	612	. PROBABLE LEFT ATRIAL ENLARGEMENT.....P >50mS, <-0.10mV V1
PR	190	. RSR' IN V1 OR V2, RIGHT VCD OR RVH.....QRS area positive & R' V1/V2
QRSD	91	. ST DEPRESSION V1-V3, SUGGEST RECORDING POSTERIOR LEADS
QT	336	. BASELINE WANDER IN LEAD(S) V6
QTcB	430	
QTcF	396	
--AXIS--		
P	63	
QRS	57
T	63

- BORDERLINE ECG -

12 Lead; Standard Placement Unconfirmed Diagnosis



Device: Speed: 25 mm/sec Limb: 10 mm/mV Chest: 10.0 mm/mV F 60~ 0.15-150 Hz 100B CL P?